



Case Report

Synchronous Double Primary Angiosarcoma Originating from the Stomach and Rectum: A Case Report and a **Literature Review**



Tanju Kapagan^{1*0}, Nilüfer Bulut¹⁰, Gokmen Umut Erdem¹⁰, Süleyman Yıldırım²⁰, Zeynep Betül Erdem³⁰, Halil Sahin²

- ¹Başakşehir Çam and Sakura City Hospital, Department of Medical Oncology, 34480 Istanbul, Turkey
- ²Başakşehir Çam and Sakura City Hospital, Department of Gastroenterology, 34480 Istanbul, Turkey
- ³Başakşehir Çam and Sakura City Hospital, Department of Pathology, 34480 Istanbul, Turkey

Abstract

Angiosarcomas originating from the gastrointestinal tract are rare but highly aggressive tumors with poor prognosis. These tumors can be misdiagnosed as benign and malignant gastrointestinal tract lesions. The definitive histological diagnosis of angiosarcomasis made by pathologists based on immunohistochemical analysis demonstrating cluster of differentiation 31 (CD31), factor VIII-related antigen (FVIIIRAg), erythroblast transformation specific related gene (ERG), and cluster of differentiation 34 (CD34). Angiosarcomas are treated with a single or multimodality approach that may include resection, radiotherapy, chemotherapy, and palliative care, depending on the stage of disease and the condition of the patient. No matter the treatment option, metastasis and death rates are substantially highin patients with angiosarcoma. In this context, a 59-year-old male with synchronous double primary angiosarcoma arising from the gastric and rectum who presented with the complaint of abdominal pain and distention to the outpatient clinic is presented in this case report, along with a brief literature review.

Keywords: Cancer, Gastrointestinal bleeding, Sarcoma, Synchronous angiosarcoma

Cite this article as: Kapagan T, Bulut N, Erdem GU, Yıldırım S, Erdem ZB, Sahin H. Synchronous double primary angiosarcoma originating from the stomach and rectum: a case report and a literature review. Arch Iran Med. 2024;27(3):168-173. doi: 10.34172/ aim.2024.25

Received: January 31, 2024, Accepted: February 12, 2024, ePublished: March 1, 2024

Introduction

Angiosarcomas are aggressive tumors arising from blood and lymphatic vessels, 1,2 often observed in men in the sixth and seventh decades.3-5 These tumors are likely to be confused with ulcerous lesions since they are rarely encountered in daily clinical practice, and thus cancer diagnosis is often missed.⁶ Angiosarcomas may be treated with a single or multi-modality approach that primarily chemotherapy, including anthracyclines, dacarbazine, cisplatin, vinca alkaloids, thalidomide agents, or tyrosine kinase inhibitors such as pazopanib, sorafenib, or sunitinib, along with surgical resection, radiotherapy, plasma argon coagulation, and palliative care. 7,8 In light of the foregoing information, a 59-year-old male diagnosed with angiosarcoma both in the stomach and rectum with treatment unresponsiveness and short survival has been addressed in this case report.

Case Report

A 59-year-old male patient presented with a complaint of abdominal pain and distension. Abdominal ultrasonography revealed multiple cystic lesions in the hepatic and splenic parenchyma and free fluid in the abdomen. Follow-up magnetic resonance imaging

demonstrated a massive amount of free fluid in the abdomen and multiple cystic lesions in the hepatic and splenic parenchyma, the largest of which measured 60×51 mm. The signal intensity of the lesions was hypointense on the T1-weighted image and hyperintense on the T2-weighted image. In addition, an increase in the symmetrical wall thickness was detected in the distal rectum. Upper endoscopy and colonoscopy examinations were requested for gastrointestinal (GI) tract cancer screening. Gastroscopy revealed a 1.5-cm ulcerated lesion that was surrounded by a raised hyperemic halo in the distal stomach corpus (Figure 1A), and colonoscopy represented a diminutive polyp in the rectum (Figure 1B). Biopsy samples taken from the stomach and rectum had similar pathological features, suggesting endothelial angiosarcoma. Histopathologic examination of both localizations (i.e., stomach and rectum) revealed focally ulcerated and hyperplastic epithelium with a tumoral infiltration in the lamina propria. Neoplastic cells were spindled to be epithelioid-shaped with large, hyperchromatic, and pleomorphic nuclei, forming solid sheets, focally cleft-like spaces, and rarely intracytoplasmic lumens, expanding lamina propria around gastric and rectal crypts and glands. On

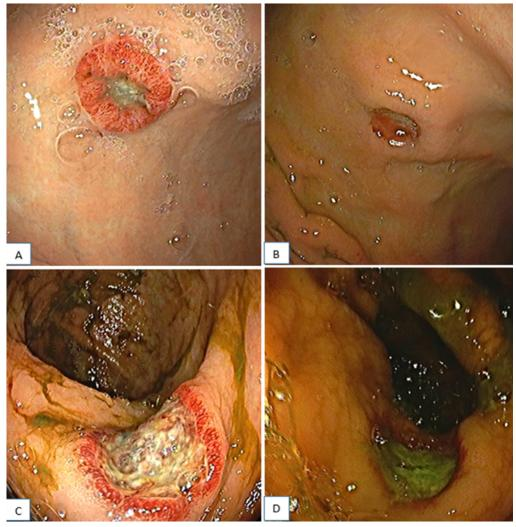

Figure 1. The Endoscopic Findings of Angiosarcoma in the Stomach (A, B) and Rectum (C, D) Before (A, C) and After (B, D) Treatment

immunohistochemical analyses, both tumors showed diffuse ERG (Figure 2 A-B), CD31 (Figure 2 C-D), and CD34 (Figure 2 E-F) expression, whereas cytokeratin [anti-cytokeratin monoclonal antibodies (AE1/AE3)], epithelial membrane antigen (EMA), human herpesvirus 8 (HHV8), special AT (adenine and thymine)-rich sequence-binding protein 2, sex-determining region Y-related high-mobility group box 10 protein (SOX10), 100% soluble protein (S100), and cytomegalovirus were all negative. Cytologic analysis of abdominal fluid and the fine needle aspiration biopsy taken from the cystic lesion demonstrated hemorrhagic effusion and mixed-type inflammatory cells in the hepatic region, respectively. The patient was started on 75 mg/m² of doxorubicin once every 3 weeks. However, control gastroscopy and colonoscopy did not reveal any significant improvement in the gastric and rectal lesions after the completion of three cycles of treatment (Figure 1C-D). On the other hand, the positron emission tomography and computed tomography scans performed after the treatment revealed an increase in the 18F-fluorodeoxyglucose uptake in newly developed metastatic nodes in the supra/infra diaphragmatic regions.

The patient's general condition gradually deteriorated, and he died four months after diagnosis.

Literature Review and Discussion

A thorough review of the literature revealed 23 cases diagnosed with synchronous double primary angiosarcoma originating from the GI system (Table 1). 8-28

Demographic characteristics, initial symptoms, and immunohistochemical features of our case and these 23 cases, as well as the applied treatment approaches, were tabulated using descriptive statistics (Table 2).

In a study conducted by Schizas et al with 110 patients with angiosarcoma originating from the GI tract, of whom nearly 60% were male, whose mean age was approximately 62 years. In addition, 14 patients were diagnosed with synchronous double primary angiosarcoma originating from the GI system. The 6-month survival rate of these 14 patients, who mainly had symptoms such as GI bleeding, abdominal pain, and obstructive symptoms, was 23.08%. The univariate and multivariate logistic regression analyses revealed that surgical tumor resection was a significant factor in patients' survival rates.²⁹

Table 1. Cases of Synchronous Double Primary Angiosarcoma of the Gastrointestinal Tract (Modified From Zacarias Fohrding L et al ¹⁹)

Reference	Age (Years)/ Gender	Initial Symptoms	Tumor Localizations	IHC	Radiation History	Treatment	Outcome
Fukita et al 9	80/M	Melena and dyspnea	Gastric, duodenum, and large bowel	FVIIIRAg, CD31, and CD34	None	None (PC)	Died shortly
De Francesco et al ¹⁰	68/M	Haemoptysis and melena	Gastric, small bowel, lung, and thyroid	CD31	None	Chemotherapy	Died after 75 days
Navarro-Chagoya et al ¹¹	45/M	Melena and weight loss	Small bowel (multifocal)	FVIIIRAg, CD31, and pancytokeratin	Radiation	Resection	NA
Leong et al 12	60/M	Dyspnea and weakness	Gastric and duodenum	CD31, vimentin, and pancytokeratin	NA	Resection	NA
Taxy and Battifora 13	64/M	GI bleeding	Small bowel (multifocal)	FVIIIRAg and vimentin	None	Resection	Died after one year
Taxy and Battifora 13	57/M	NA	lleocecal valve, small bowel, and mesentery	FVIIIRAg	None	Resection	Died in several days
Louie et al 14	78/M	Failure to thrive	Large bowel (multifocal)	ERG, CD31	None	None (PC)	Died shortly
Brown et al 15	77/M	Rectal bleeding and obstructive bowel	Rectum and sigmoid colon	NA	NA	Resection	Died after 6 months
Chen et al 16	77/F	Melena and dizziness	Gastric and large bowel	Pancytokeratin, CD31, CD34, EMA, and vimentin	None	Refused chemotherapy (PC)	Died after 3 months
Radić et al ¹⁷	61/M	Fever (39°C), sweats, and vomiting	Large bowel (multifocal)	ERG, CD31, CD34, vimentin, and CD117	None	Resection	Died after 60 days
Pagni et al 18	74/M	Anemia and melena	Gastric and recuml	FVIIIRAg and CD31	NA	None (PC)	NA
Zacarias Föhrding et al ¹⁹	84/M	Anemia and melena	Small bowel (multifocal)	CD31, vimentin, and CD34	None	Resection	NA
Martínez-Alcalá García et al ²⁰	78/M	Anemia	Duodenum and jejunum	CD31	None	None (PC)	Died after 4 months
Wolov et al 21	80/F	Peripheral edema and abdominal distension	Small and large bowel	FVIIIRAg	Radiation	Resection	Died after 2 weeks
Wolov et al 21	69/F	Anorexia, weight loss, and hematochezia	Small and large bowel	FVIIIRAg	Radiation	Resection	Died after 23 days
Shi et al ²²	62/M	Appetite, weakness, melaena, and weight loss	Jejunum (multifocal)	Vimentin, CD31, CD34, and pancytokeratin	None	Resection	NA
Policarpio- Nicolas et al ²³	51/F	Appetite and abdominal pain	Small bowel and appendix	FVIIIRAg, CD31, and CD34	Radiation	Resection	Died after 10 months
Takahashi et al ²⁴	85/M	Fever (40°C) and abdominal distension	Small bowel (multifocal)	FVIIIRAg, CD31, CD34, and vimentin	None	Resection	Died after 42 days
Mohammed et al ²⁵	25/F	Abdominal pain and weight loss	Small and large bowel	NA	None	Resection	Died after 11 days
Delvaux et al ²⁶	67/M	Weight loss, abdominal pain, and melena	Small bowel (multifocal)	FVIIIRAg, CD31, and CD34	None	Resection	Died after 3 months
Al Ali et al ²⁷	87/M	Weakness	Duodenum and jejunum	NA	None	Endoscopy, argon plasma coagulation	Died after 6 weeks
Grewal et al 28	73/M	Weakness and melena	Duodenum and jejunum	NA	Radiation	Resection	Died after 4 months
Nai et al ⁸	73/M	Chest pain, dyspnea, and melena	Duodenum and jejunum	CD34, vimentin, Wilm's tumor-1, and Vwf	None	Resection	Died in a short time
Present case	59/M	Abdominal distention and pain	Gastric and rectum	ERG, CD31, and CD34	None	Chemotherapy	Died after 4 months

Note. EMA: Epithelial membrane antigen; ERG: Erythroblast transformation specific related gene; FVIIIRAg: Factor VIII-related antigen; IHC: Immunohistochemical; NA: Not available; M: Male; F: Female; PC: Palliative care; Vwf: von Willebrand factor.

Table 2. Patients' Age, Gender, Symptoms, Treatments, and Immunohistochemical Features

		Age			
	Mean (y)	Median (y)	Minimum (y)- Maximum (y)		
Gender					
Female (n=5)	60	69	25-80		
Male (n = 19)	70	73	45-87		
		N	Percent		
Symptoms					
GI bleeding		13	54.20		
Weight loss		5	20.80		
Weakness		4	16.70		
Abdominal pain		4	16.70		
Anemia		3	12,.50		
Dyspnea		3	12.50		
Abdominal distan	siyon	3	12.50		
Appetite		2	8.30		
Fever		2	8.30		
Anorexia		1	4.20		
Chest pain		1	4.20		
Dizziness		1	4.20		
Failure to thrive		1	4.20		
Obstructive bowe	·l	1	4.20		
Peripheral edema		1	4.20		
Sweats vomiting		1	4.20		
IHC markers					
CD31		15	62.50		
FVIIIRAg		10	41.60		
CD34		10	41.60		
Vimentin		8	33.30		
Pancytokeratin		4	16.70		
ERG		3	12.50		
CD117		1	4.20		
CKAE1/AE3		1	4.20		
EMA		1	4.20		
Vwf		1	4.20		
Wilm's tumor-1		1	4.20		
NA		4	16.70		
Treatments					
Resection		16	66.7		
Palliative care		5	20.8		
Chemotherapy		2	8.3		
Endoscopic argon	ı plasma coagulation	ı 1	4.2		

Note. EMA: Epithelial membrane antigen; ERG: Erythroblast transformation specific related gene; FVIIIRAg: Factor VIII-related antigen; GI: Gastrointestinal; HC: Immunohistochemical; NA: Not available; M: Male; F: Female; vWF: von Willebrand factor.

In another study conducted on 25 angiosarcoma patients, a strong correlation was found between the presence of angiosarcoma and CD31 and ERG among the immunohistochemical parameters.³⁰

In a systematic review, including 33 patients with primary colorectal angiosarcoma, it was concluded that the best treatment modality is either stand-alone complete surgical resection or complete surgical resection in combination with post-surgical chemotherapy.³¹

Another systematic review, including 12 patients with primary small bowel angiosarcoma, reported that 9 of the 10 patients who were treated with only one of the following treatment modalities of surgery, chemotherapy, or argon plasma coagulation died within 1 year.²⁴

Conclusion

In conclusion, combination treatment with surgical resection remains a cornerstone treatment strategy for angiosarcomas. However, it is important to note that the rate of local recurrence, metastasis, or death as a result of diagnostic delays due to the aggressive nature of tumors is still extremely high regardless of the treatment options used alongside surgical resection.

Authors' Contribution

Conceptualization: Tanju Kapagan, Nilüfer Bulut, Gokmen Umut Erdem, and Süleyman Yıldırım.

Data curation: Tanju Kapagan, Nilüfer Bulut, Gokmen Umut Erdem, and Süleyman Yıldırım.

Formal analysis: Tanju Kapagan.

Investigation: Süleyman Yıldırım, Zeynep Betül Erdem, and Halil Sahin.

Methodology: Tanju Kapagan, Nilüfer Bulut, Gokmen Umut Erdem, Süleyman Yıldırım, Zeynep Betül Erdem, and Halil Sahin.

Project administration: Tanju Kapagan.

Resources: Tanju Kapagan, Nilüfer Bulut, Gokmen Umut Erdem, Süleyman Yıldırım, Zeynep Betül Erdem, and Halil Sahin.

Software: Nilüfer Bulut.

Supervision: Tanju Kapagan, Nilüfer Bulut, Gokmen Umut Erdem, Süleyman Yıldırım, Zeynep Betül Erdem, and Halil Sahin.

Validation: Tanju Kapagan.

Visualization: Tanju Kapagan, Nilüfer Bulut, Gokmen Umut Erdem, and Süleyman Yıldırım.

Writing-original draft: Tanju Kapagan, Nilüfer Bulut, Gokmen Umut Erdem, and Süleyman Yıldırım.

Writing-review & editing: Tanju Kapagan, Nilüfer Bulut, Gokmen Umut Erdem, Süleyman Yıldırım, Zeynep Betul Erdem, Halil Sahin.

Competing Interests

The authors declare that they have no conflict of interests.

Ethical Approval

Written informed consent was obtained from the individual for the publication of any potentially identifiable images or data included in this article.

Funding

This research received no specific grant from funding agencies in the public, commercial, or not-for-profit sectors.

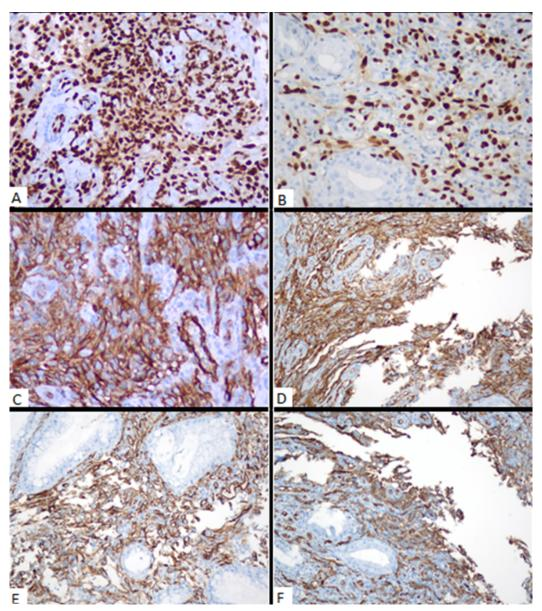

Figure 2. ERG (A, B), CD31 (C, D), and CD34 (E, F) Immunohistochemical Findings of Angiosarcoma in the Stomach and Rectum, Respectively

References

- 1. Peng X, Duan Z, Yin H, Dai F, Liu H. Ovarian epithelioid angiosarcoma complicating pregnancy: a case report and review of the literature. J Int Med Res. 2021;49(5):3000605211019641. doi: 10.1177/03000605211019641.
- Noujaim J, Thway K, Bajwa Z, Bajwa A, Maki RG, Jones RL, et al. Epithelioid sarcoma: opportunities for biology-driven targeted therapy. Front Oncol. 2015;5:186. doi: 10.3389/ fonc.2015.00186.
- Bhaludin BN, Thway K, Adejolu M, Renn A, Kelly-Morland C, Fisher C, et al. Imaging features of primary sites and metastatic patterns of angiosarcoma. Insights Imaging. 2021;12(1):189. doi: 10.1186/s13244-021-01129-9.
- 4. Spiker AM, Mangla A, Ramsey ML. Angiosarcoma. In: StatPearls. Treasure Island, FL: StatPearls Publishing; 2022.
- Lydiatt WM, Shaha AR, Shah JP. Angiosarcoma of the head and neck. Am J Surg. 1994;168(5):451-4. doi: 10.1016/s0002-9610(05)80097-2.
- Sharko A, Samuel S, Ying GW, Prasad S, Baig S. Gastric epithelioid angiosarcoma: an unexpected tumor in an unexpected location. Cureus. 2021;13(5):e15049. doi: 10.7759/cureus.15049.
- 7. Grünwald V, Karch A, Schuler M, Schöffski P, Kopp HG,

- Bauer S, et al. Randomized comparison of pazopanib and doxorubicin as first-line treatment in patients with metastatic soft tissue sarcoma age 60 years or older: results of a German intergroup study. J Clin Oncol. 2020;38(30):3555-64. doi: 10.1200/jco.20.00714.
- Nai Q, Ansari M, Liu J, Razjouyan H, Pak S, Tian Y, et al. Primary small intestinal angiosarcoma: epidemiology, diagnosis and treatment. J Clin Med Res. 2018;10(4):294-301. doi: 10.14740/jocmr3153w.
- Fukita Y, Yasuda I, Ishibashi H, Asaki T, Adachi S, Toyomizu M, et al. [Multifocal angiosarcoma of the gastrointestinal tract: a case report]. Nihon Shokakibyo Gakkai Zasshi. 2017;114(9):1665-74. doi: 10.11405/nisshoshi.114.1665. [Japanese].
- 10. De Francesco V, Bellesia A, Corsi F, Pennella A, Ridola L, Zullo A. Multifocal gastrointestinal angiosarcoma: a challenging diagnosis? J Gastrointestin Liver Dis. 2015;24(4):519-22. doi: 10.15403/jgld.2014.1121.244.asm.
- Navarro-Chagoya D, Figueroa-Ruiz M, López-Gómez J, Nava-Leyva H, Álvarez-Ponce CE, Guzmán-Sombrero G, et al. Obscure gastrointestinal bleeding due to multifocal intestinal angiosarcoma. Int J Surg Case Rep. 2015;10:169-72. doi: 10.1016/j.ijscr.2015.03.049.
- 12. Leong J, Rascon MA, Kaushik N. Multifocal angiosarcoma of

- the gastrointestinal tract. Endoscopy. 2008;40 Suppl 2:E252-3. doi: 10.1055/s-2008-1077645.
- Taxy JB, Battifora H. Angiosarcoma of the gastrointestinal tract. A report of three cases. Cancer. 1988;62(1):210-6. doi: 10.1002/1097-0142(19880701)62:1<210::aid-cncr2820620132>3.0.co;2-8.
- Louie J, Tejaswi S, Matsukuma K. Colonic angiosarcoma: a rare gastrointestinal malignancy. Clin Gastroenterol Hepatol. 2020;18(7):e75. doi: 10.1016/j.cgh.2019.04.019.
- Brown CJ, Falck VG, MacLean A. Angiosarcoma of the colon and rectum: report of a case and review of the literature. Dis Colon Rectum. 2004;47(12):2202-7. doi: 10.1007/s10350-004-0698-5.
- Chen YW, Dong J, Chen WY, Dai YN. Multifocal gastrointestinal epithelioid angiosarcomas diagnosed by endoscopic mucosal resection: a case report. World J Gastroenterol. 2020;26(29):4372-7. doi: 10.3748/wjg.v26.i29.4372.
- Radić S, Zovak M, Galović Marić A, Baturina S, Kirigin MS, Krušlin B. Multiple primary angiosarcomas of the colon. Case Rep Pathol. 2021;2021:7237379. doi:10.1155/2021/7237379.
- Pagni F, Leone BE, Ronchi S, Sartori P, Corti L, Maggioni D. Multicentric CD34 negative epithelioid angiosarcoma of the digestive system. Acta Gastroenterol Belg. 2012;75(4):466.
- Zacarias Föhrding L, Macher A, Braunstein S, Knoefel WT, Topp SA. Small intestine bleeding due to multifocal angiosarcoma. World J Gastroenterol. 2012;18(44):6494-500. doi: 10.3748/ wjg.v18.i44.6494.
- Martínez-Alcalá García F, Pérez Pozo JM, Ciria Ávila JA, Galera Davidson H, Martínez Alcalá F. [Primary multifocal epitheliod angiosarcoma as an exceptional cause of chronic anemia due to blood loss in the digestive tract]. Gastroenterol Hepatol. 2012;35(4):295-6. doi: 10.1016/j.gastrohep.2011.11.006. [Spanish].
- 21. Wolov RB, Sato N, Azumi N, Lack EE. Intraabdominal "angiosarcomatosis" report of two cases after pelvic irradiation. Cancer. 1991;67(9):2275-9. doi: 10.1002/1097-0142(19910501)67:9<2275::aidcncr2820670911>3.0.co;2-6.
- 22. Shi H, Zhen T, Zhang F, Dong Y, Han A. Multifocal epithelioid

- angiosarcoma of the jejunum: a case report. Pathology. 2016;48(1):91-3. doi: 10.1016/j.pathol.2015.11.013.
- 23. Policarpio-Nicolas ML, Nicolas MM, Keh P, Laskin WB. Postradiation angiosarcoma of the small intestine: a case report and review of literature. Ann Diagn Pathol. 2006;10(5):301-5. doi: 10.1016/j.anndiagpath.2005.09.006.
- 24. Takahashi M, Ohara M, Kimura N, Domen H, Yamabuki T, Komuro K, et al. Giant primary angiosarcoma of the small intestine showing severe sepsis. World J Gastroenterol. 2014;20(43):16359-63. doi: 10.3748/wjg.v20.i43.16359.
- Mohammed A, Aliyu HO, Liman AA, Abdullahi K, Abubakar N. Angiosarcoma of the small intestine. Ann Afr Med. 2011;10(3):246-8. doi: 10.4103/1596-3519.84702.
- Delvaux V, Sciot R, Neuville B, Moerman P, Peeters M, Filez L, et al. Multifocal epithelioid angiosarcoma of the small intestine. Virchows Arch. 2000;437(1):90-4. doi: 10.1007/ s004280000183.
- 27. Al Ali J, Ko HH, Owen D, Steinbrecher UP. Epithelioid angiosarcoma of the small bowel. Gastrointest Endosc. 2006;64(6):1018-21. doi: 10.1016/j.gie.2006.04.020.
- 28. Grewal JS, Daniel AR, Carson EJ, Catanzaro AT, Shehab TM, Tworek JA. Rapidly progressive metastatic multicentric epithelioid angiosarcoma of the small bowel: a case report and a review of literature. Int J Colorectal Dis. 2008;23(8):745-56. doi: 10.1007/s00384-007-0420-x.
- Schizas D, Mastoraki A, Giannakodimos I, Giannakodimos A, Ziogou A, Katsaros I, et al. Primary angiosarcoma of the gastrointestinal tract: a systematic review of the literature. J Invest Surg. 2022;35(2):400-8. doi: 10.1080/08941939.2020.1853283.
- 30. Sullivan HC, Edgar MA, Cohen C, Kovach CK, HooKim K, Reid MD. The utility of ERG, CD31 and CD34 in the cytological diagnosis of angiosarcoma: an analysis of 25 cases. J Clin Pathol. 2015;68(1):44-50. doi: 10.1136/jclinpath-2014-202629.
- 31. Wang Q, Zhao T, Mi BT, Zhang YL, Wei R, Tong HL, et al. Primary colonic angiosarcoma seen in a patient on calcium channel blocker: a case report with summary analysis of 32 other cases from the literature. Am J Case Rep. 2018;19:254-61. doi: 10.12659/ajcr.907287.

© 2024 The Author(s). This is an open-access article distributed under the terms of the Creative Commons Attribution License (http://creativecommons.org/licenses/by/4.0), which permits unrestricted use, distribution, and reproduction in any medium, provided the original work is properly cited.